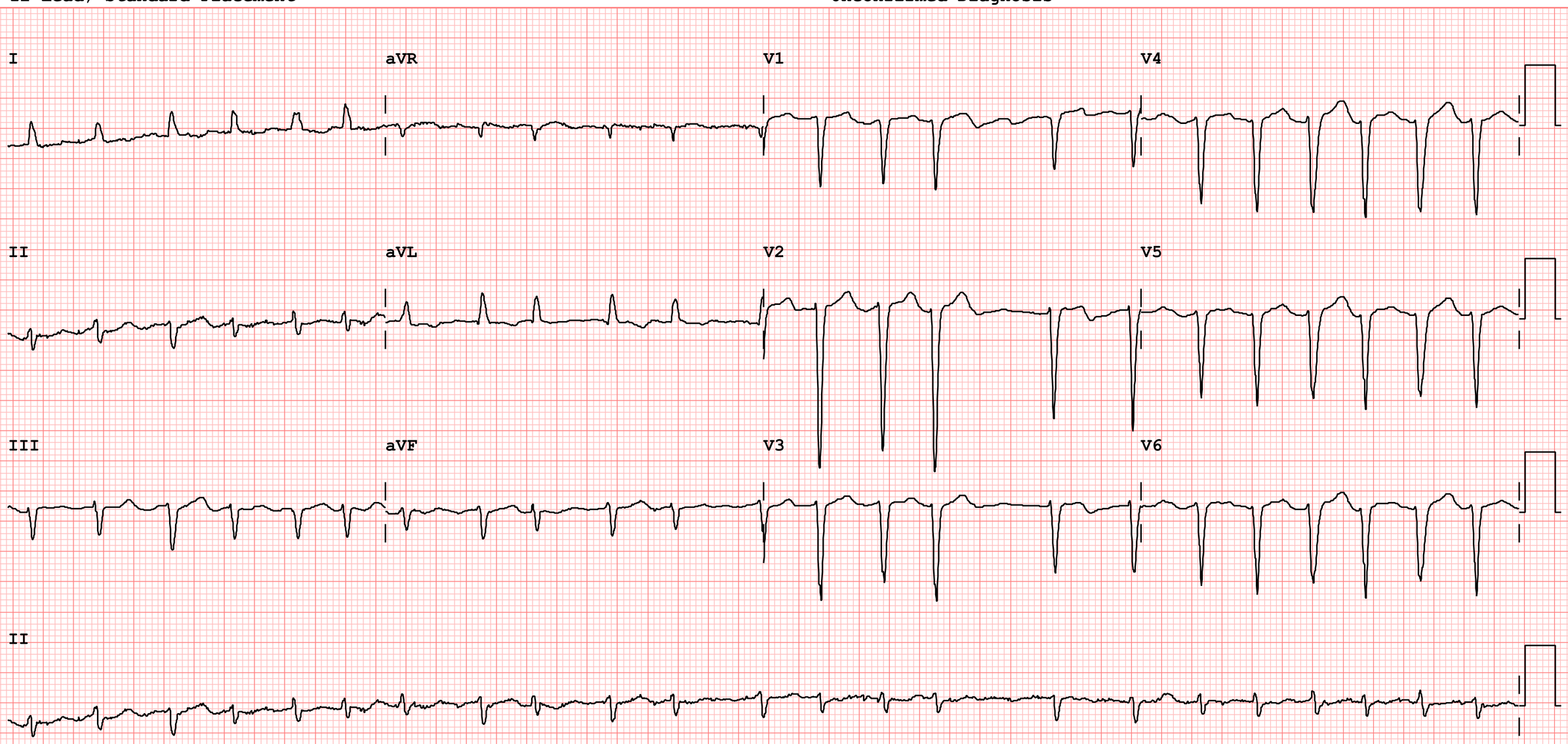
MALYALA RAMAKRISHNAM 18/11/2021 13:09:47

75 Years Male SRINIVASA HEART CENTRE,HNK,WGL.

Rate	144	. ATRIAL FIBRILLATION	? atrial activity
RR	417	. LEFT AXIS DEVIATION	QRS axis (-30,-90)
PR		. ANTERIOR INFARCT, OLD	Q >40mS, abnormal ST-T, V2-V5
QRSD	98	. NONSPECIFIC T ABNORMALITIES, LATERAL LEADS	T <-0.10mV, I aVL V5 V6
QT	315		
QTcB	488		
QTcF	422		
--AXIS--			
P			
QRS	-40		
T	113		

- ABNORMAL ECG -

12 Lead; Standard Placement Unconfirmed Diagnosis



Device: Speed: 25 mm/sec Limb: 10 mm/mV Chest: 10.0 mm/mV F 60~ 0.15-150 Hz 100B CL? P?